Femme, 34 ans

Hospitalisée en réanimation pour pancréatite aigüe grave

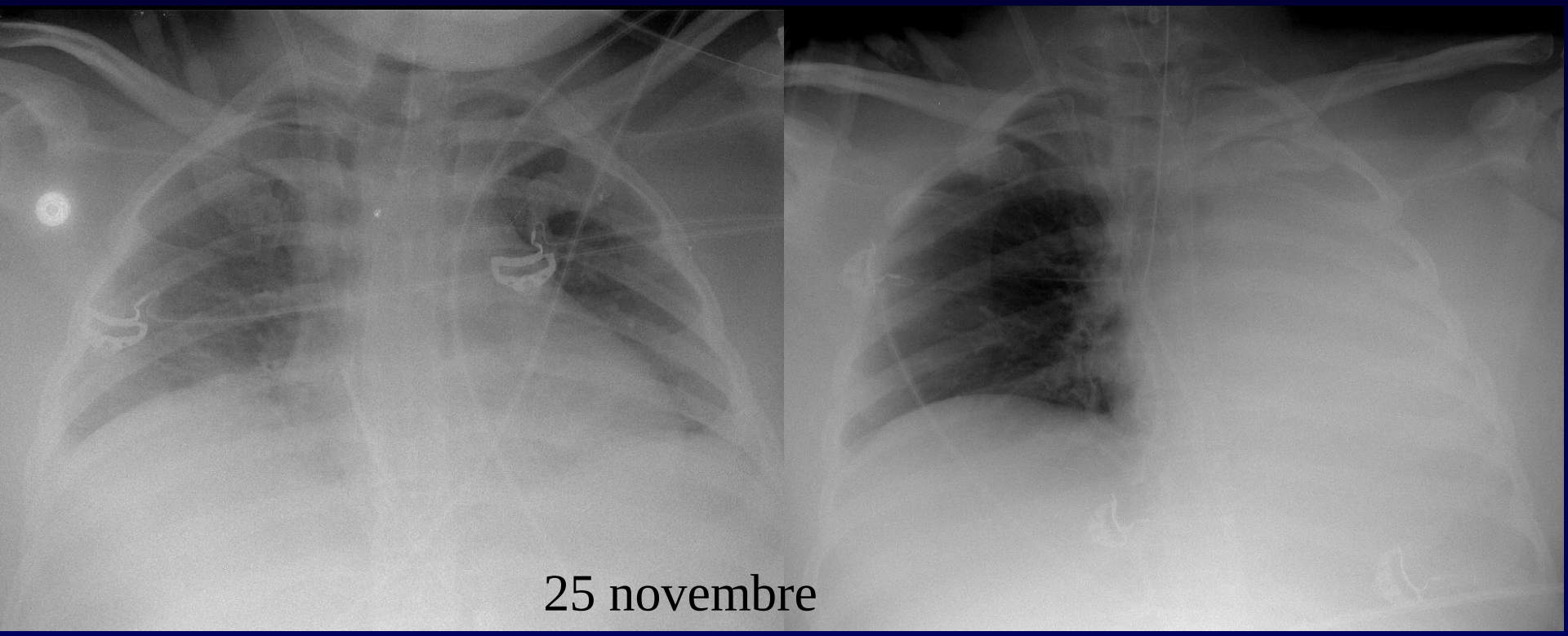

25 novembre

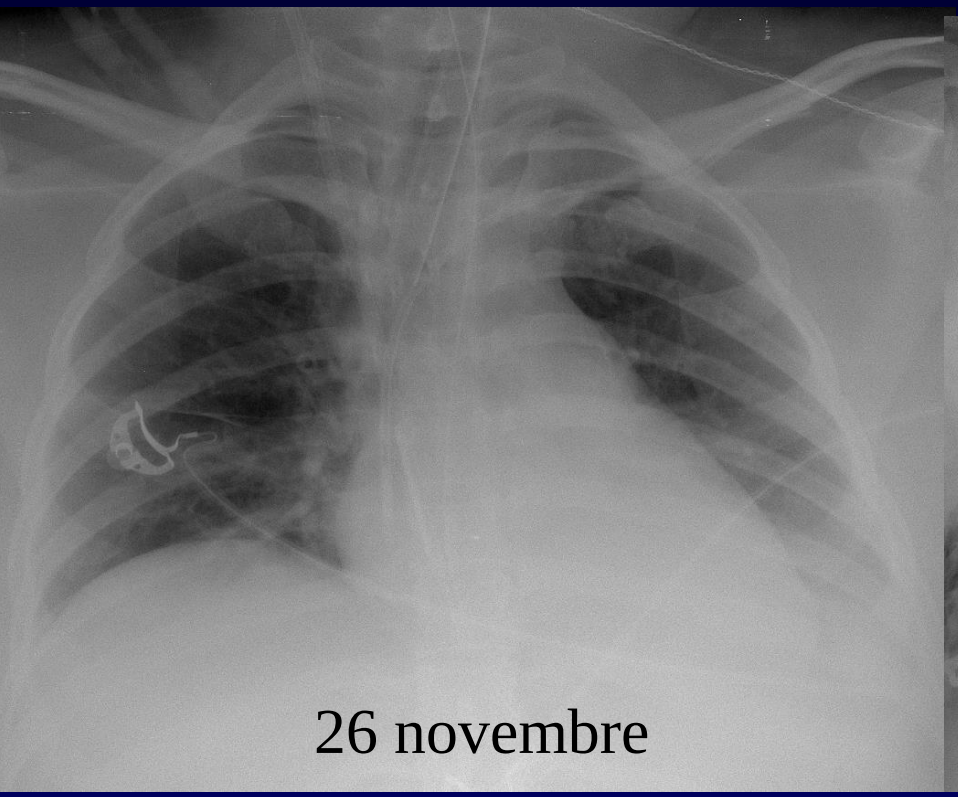

26 novembre

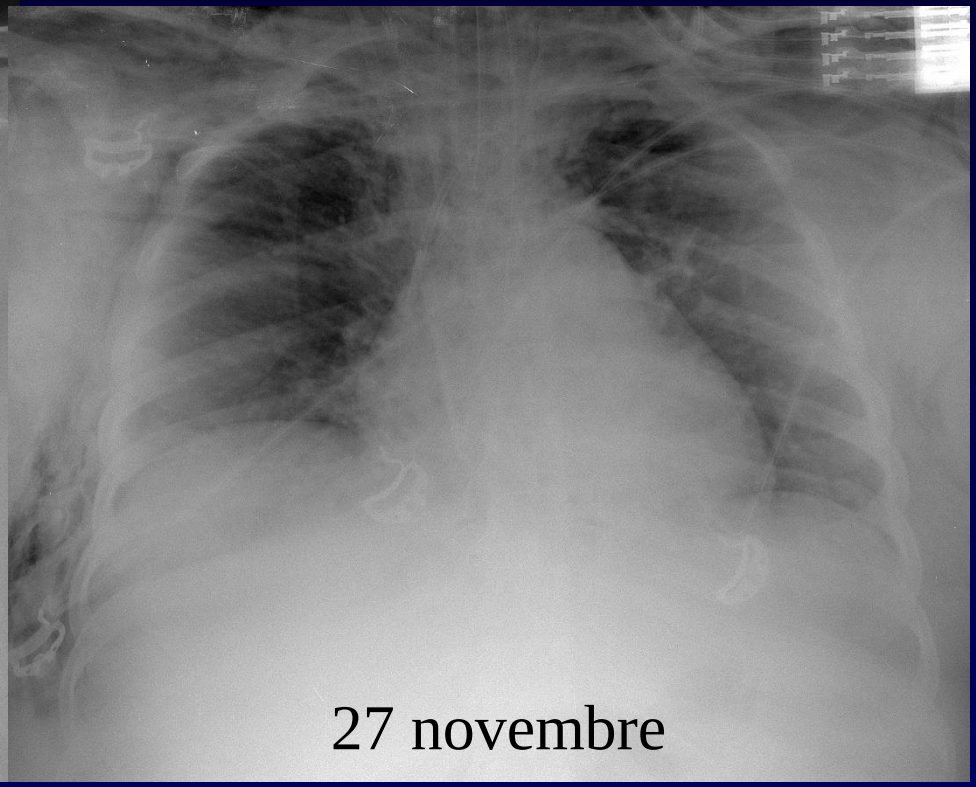

27 novembre

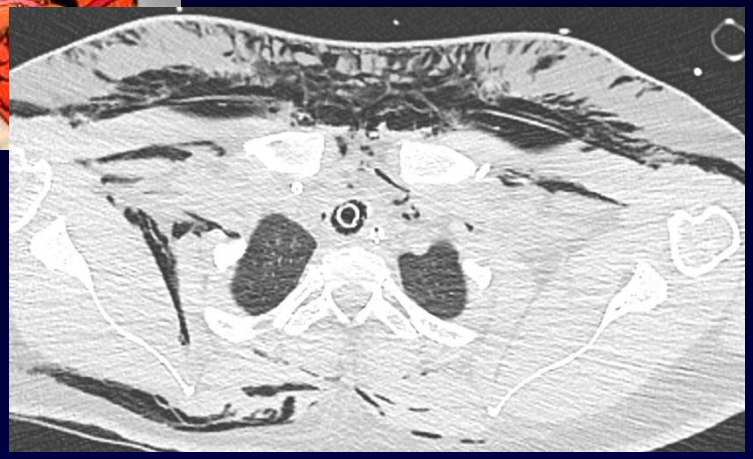

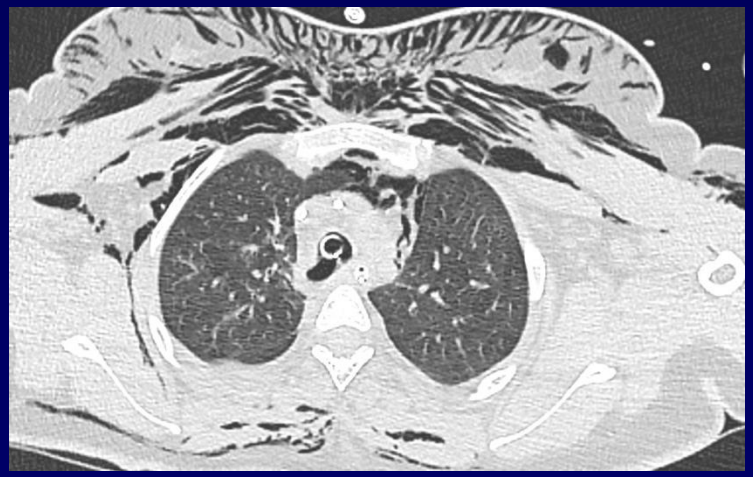
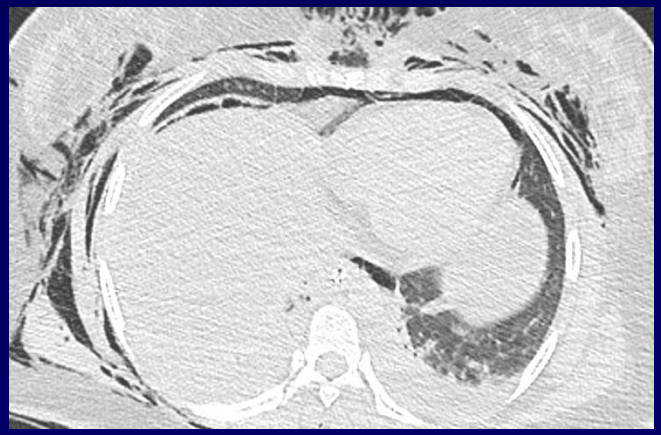

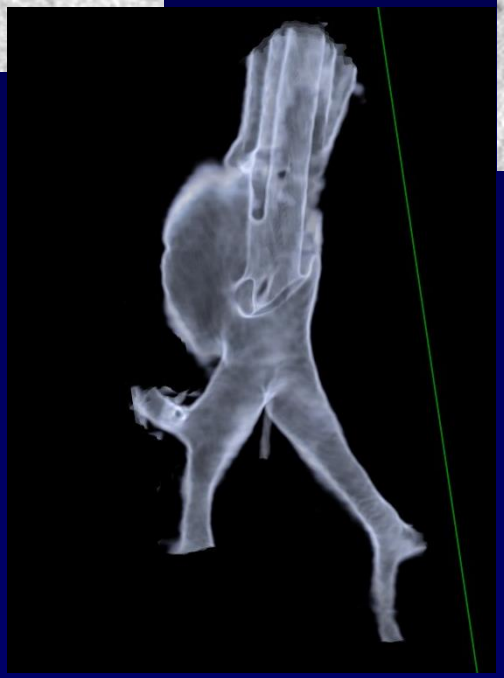

Diagnostic ?

Diagnostic

Rupture traumatique de la membraneuse trachéale lors de l'intubation

- confirmé par fibroscopie
  - rupture sur les 7 derniers cm de la trachée
  - pus en provenance du médiastin postérieur
- traitement chirurgical